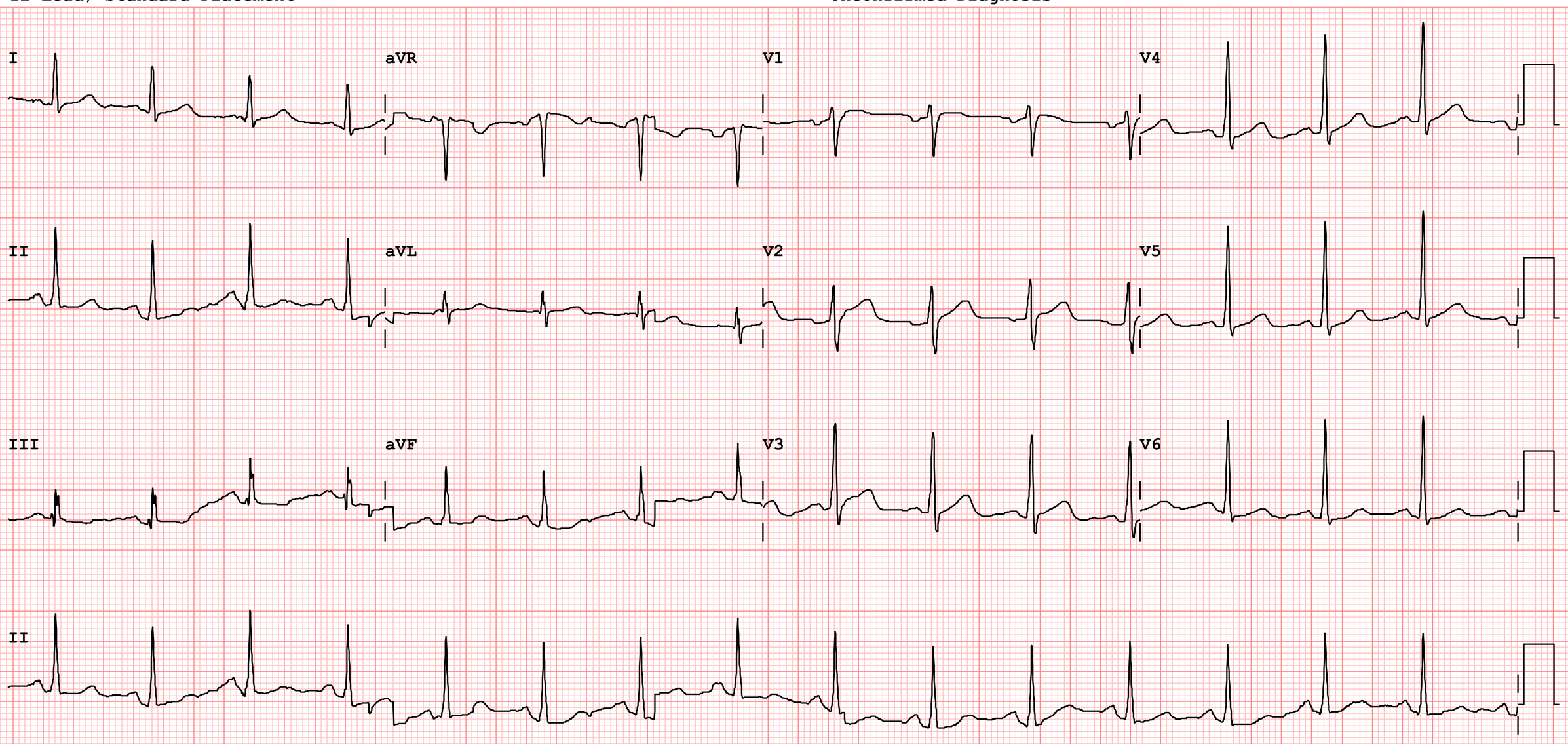
VANKDOTH HARISINGH 05/06/2022 11:06:42

48 Years Male SRINIVASA HEART CENTRE,HNK,WGL.

Rate	93	. SINUS RHYTHM.....normal P axis, V-rate 50- 99
RR	645	. PROBABLE LEFT ATRIAL ENLARGEMENT.....P >50mS, <-0.10mV V1
PR	155	. ABNORMAL R-WAVE PROGRESSION, EARLY TRANSITION.....QRS area>0 in V2
QRSD	87	. BASELINE WANDER IN LEAD(S) I,II,aVR,aVL
QT	340	
QTcB	423	
QTcF	394	
--AXIS--		
P	70	
QRS	57	
T	16	

- BORDERLINE ECG -

12 Lead; Standard Placement Unconfirmed Diagnosis



Device: Speed: 25 mm/sec Limb: 10 mm/mV Chest: 10.0 mm/mV F 60~ 0.15-150 Hz 100B CL P?